The index case was graded as WHO grade 3 based on the Ki-67 proliferation index and focal NFP expression.



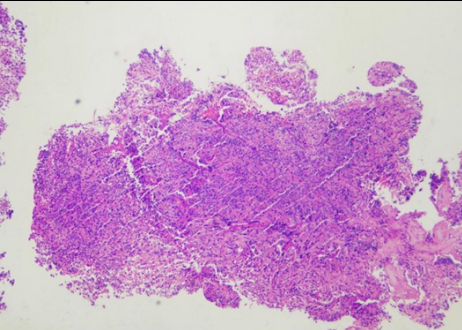

H&E (4X)



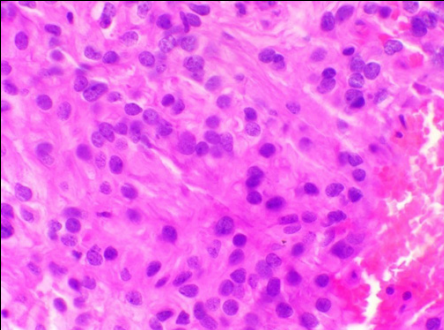

H&E, (40X)



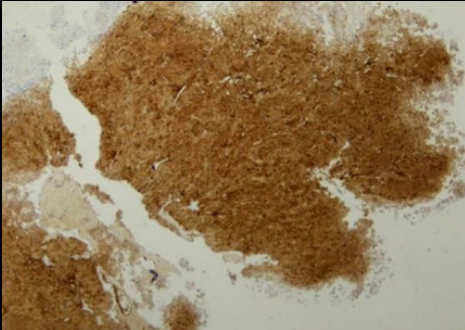

S100



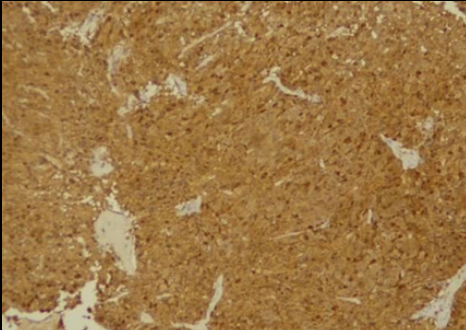

NSE



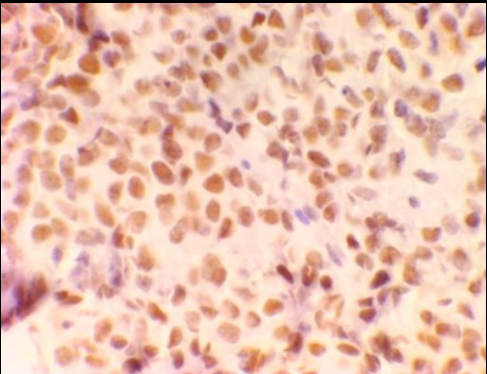

INI1



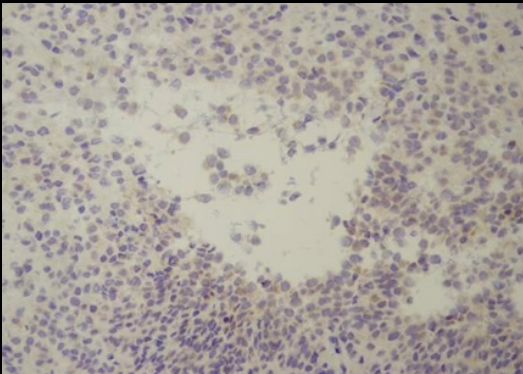

NFP



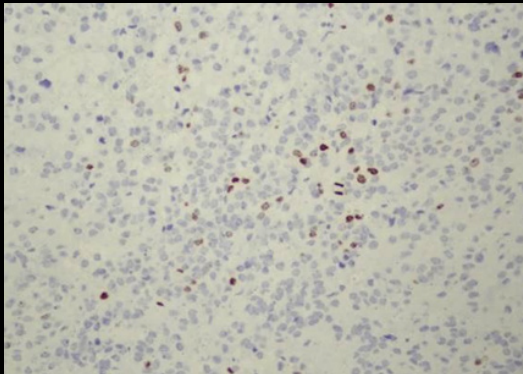

Ki-67