CORE DIAGNOSTICS™

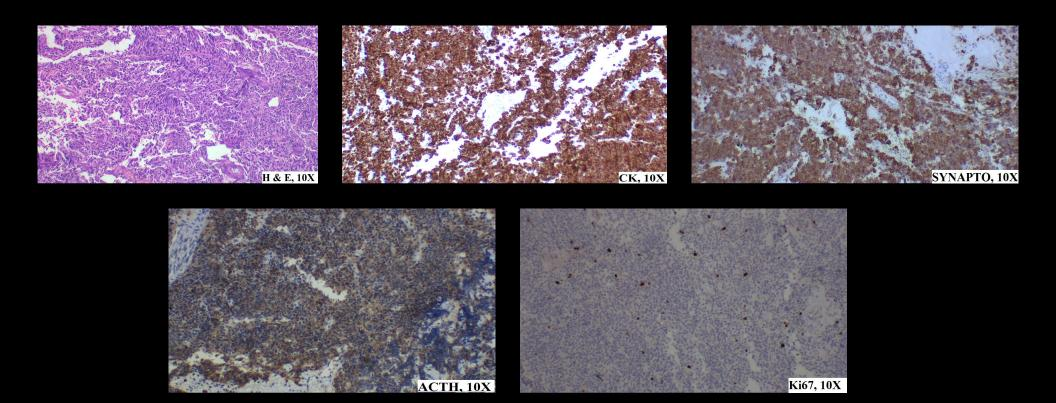

SPECIAL STAIN & IMMUNOHISTOCHEMISTRY FINDINGS:

Tumor cells were positive for CK, Synaptophysin, ACTH and CD56 with a Ki67 index of 2% and negative for CD99, p40, GH, TSH, FSH, LH and Prolactin.

Reticulin stain was performed and demonstrated distorted and fragmented staining pattern.